

Vascular lab report

Assessed by: Suleman Choudhury

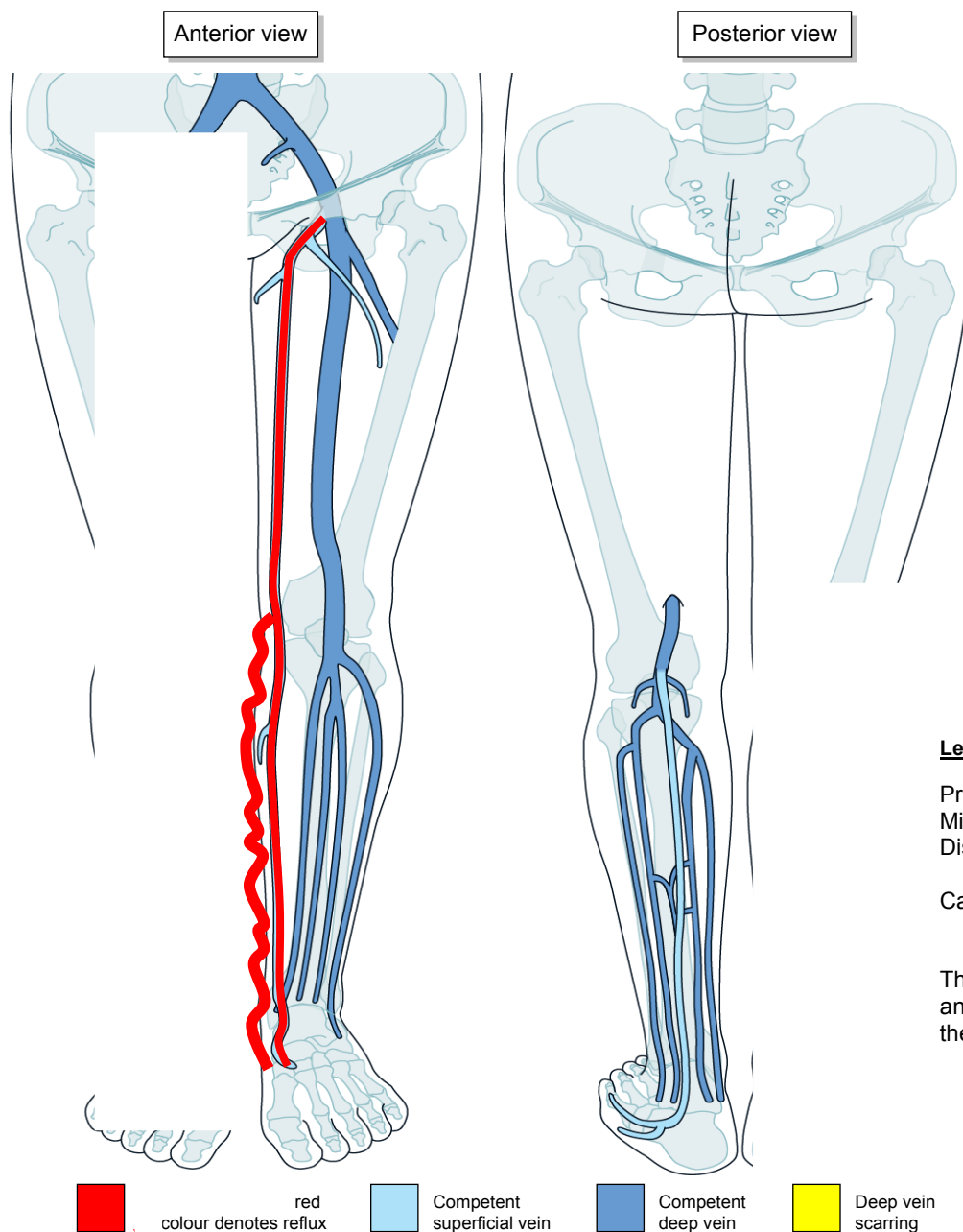

US Doppler lower limb veins Lt:

The Sapheno-Femoral Junction (SFJ) and Greater Saphenous vein (GSV) are patent and incompetent throughout. The GSV fills varicose veins (12.4mm) at the knee which courses medially to the foot.

The Sapheno-Popliteal Junction (SPJ) and Short Saphenous vein (SSV) are patent and competent.

All deep veins are all patent and competent.

No incompetent perforators detected.
